

Rate 71 Age not entered, assumed to be 50 years old for purpose of ECG interpretation
 Sinus rhythm.....normal P axis, V-rate 50- 99
 PR 141 Probable left atrial enlargement.....P >50ms, <-0.10mV V1
 QRSD 77 Left ventricular hypertrophy.....multiple voltage criteria
 QT 361 ST elev, probable normal early repol pattern.....ST elevation, age<55
 QTc 393 Baseline wander in lead(s) V4

Mr. Sivasamy / 62y / M.

--AXIS--

P 29

QRS -5

T 28

- ABNORMAL ECG -

Unconfirmed Diagnosis


  DR. Dewa
 ER PU

12 Lead; Standard Placement



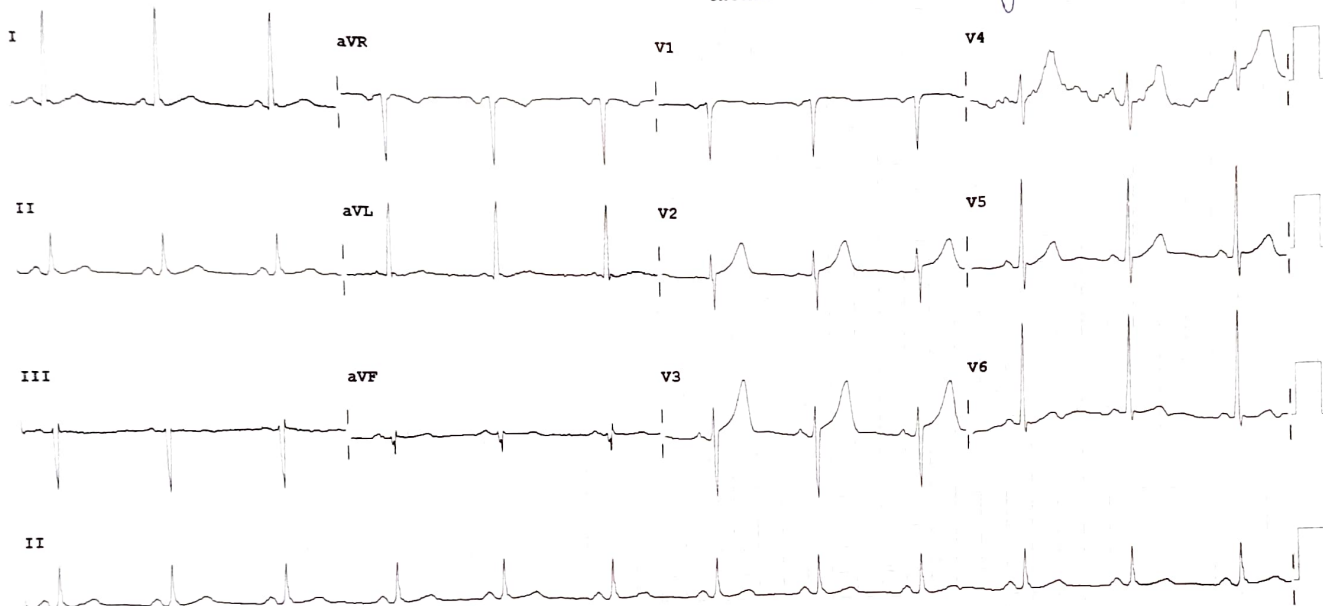

Device:

Speed: 25 mm/sec

Limb: 10 mm/mV

Chest: 10.0 mm/mV

F 60~ 0.15-100 Hz

100B CL?

P?